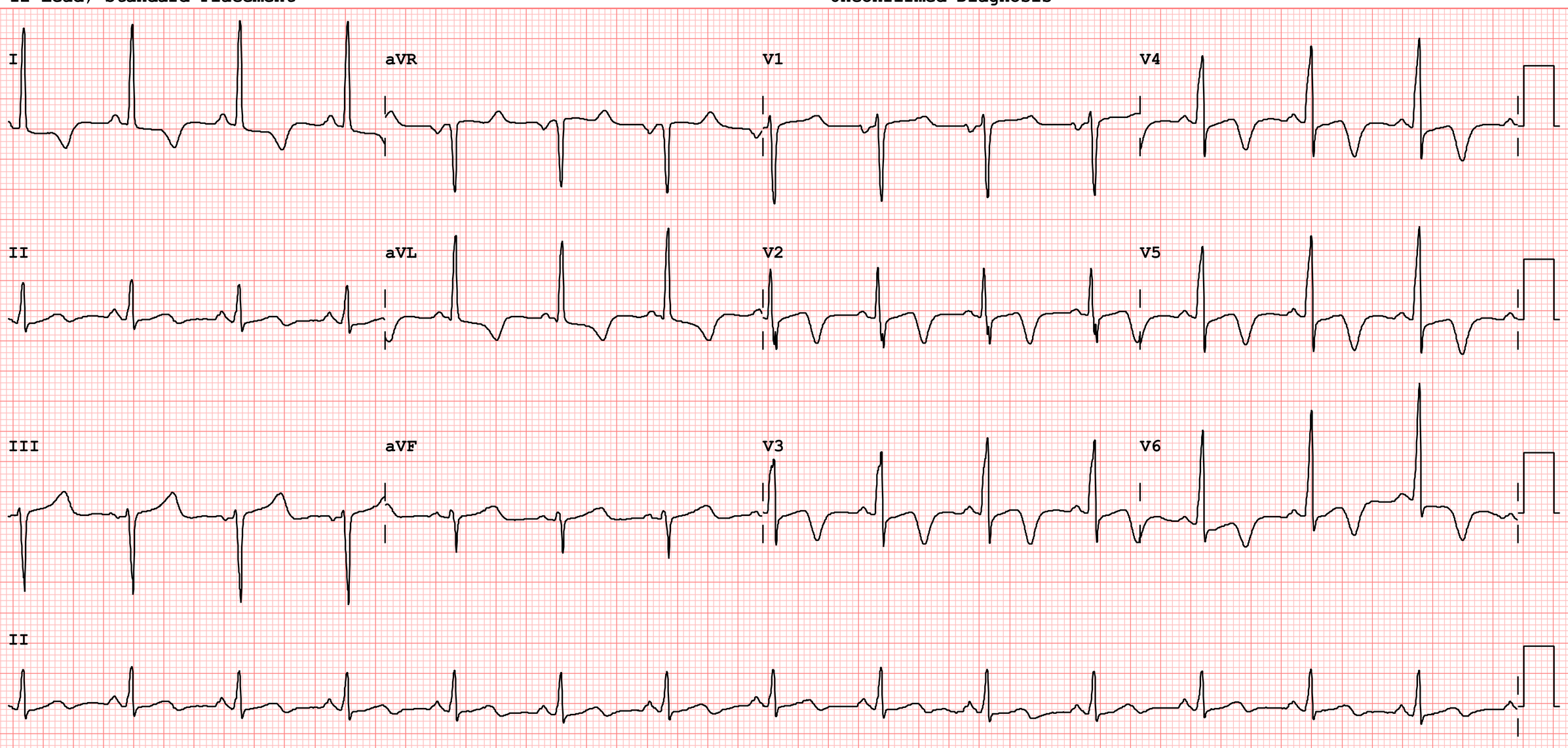
KUNAMALLA SRINIVASARAO 20/09/2021 10:24:21

51 Years Male SRINIVASA HEART CENTRE,HNK,WGL.

Rate	84	. SINUS RHYTHM	.....normal P axis, V-rate 50- 99
RR	714	. BORDERLINE SHORT PR INTERVAL	.....PR int <120mS
PR	119	. PROBABLE LEFT ATRIAL ENLARGEMENT	.....P >50mS, <-0.10mV V1
QRSD	105	. ABNORMAL R-WAVE PROGRESSION, EARLY TRANSITION	.....QRS area>0 in V2
QT	434	. LVH WITH SECONDARY REPOLARIZATION ABNORMALITY	.....multi-LVH criteria, abnrm ST-T
QTcB	514	. PROLONGED QT INTERVAL	.....QTc >500mS
QTcF	486		
--AXIS--			
P	25		
QRS	-8		
T	142		

- ABNORMAL ECG -

12 Lead; Standard Placement Unconfirmed Diagnosis



Device: Speed: 25 mm/sec Limb: 10 mm/mV Chest: 10.0 mm/mV F 60~ 0.15-150 Hz 100B CL P?